# What is the best diagnosis?

- A. Toxic epidermal necrolysis
- B. Pemphigus vulgaris
- C. Pemphigus foliaceus
- D. Bullous pemphigoid
- E. Bullous mastocytosis

Pemphigus foliaceus

Eosinophils  
And pmns



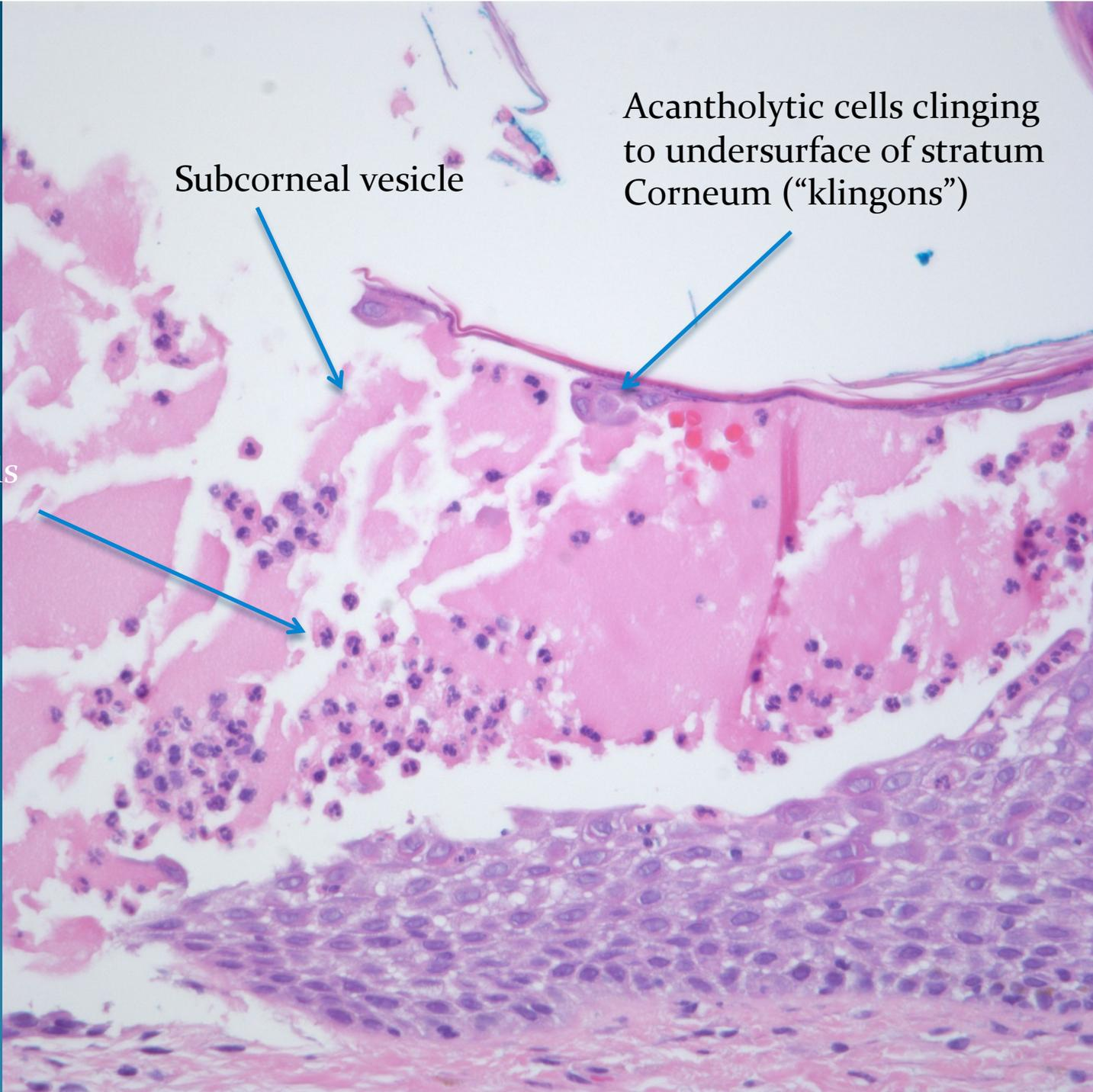

Subcorneal vesicle

Acantholytic cells clinging  
to undersurface of stratum  
Corneum ("klingons")

Eosinophils  
And pmns